



Differential diagnosis: Psoriasis

1. Well defined plaques
2. Erythema
3. Scales



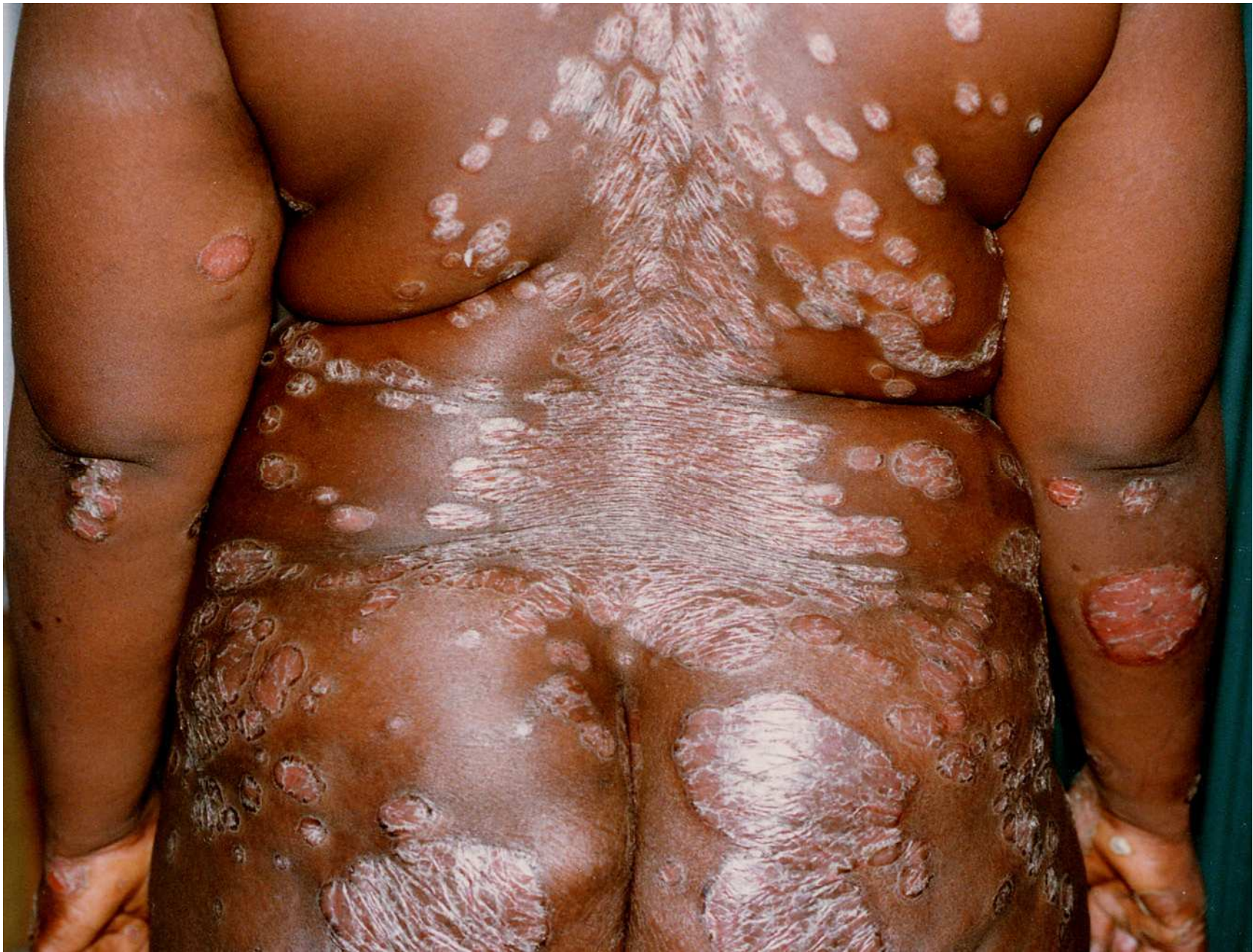

Psoriasis, detail of previous case

Credits for this slide: S. Noto, ILA Atlas of Leprosy (2009)



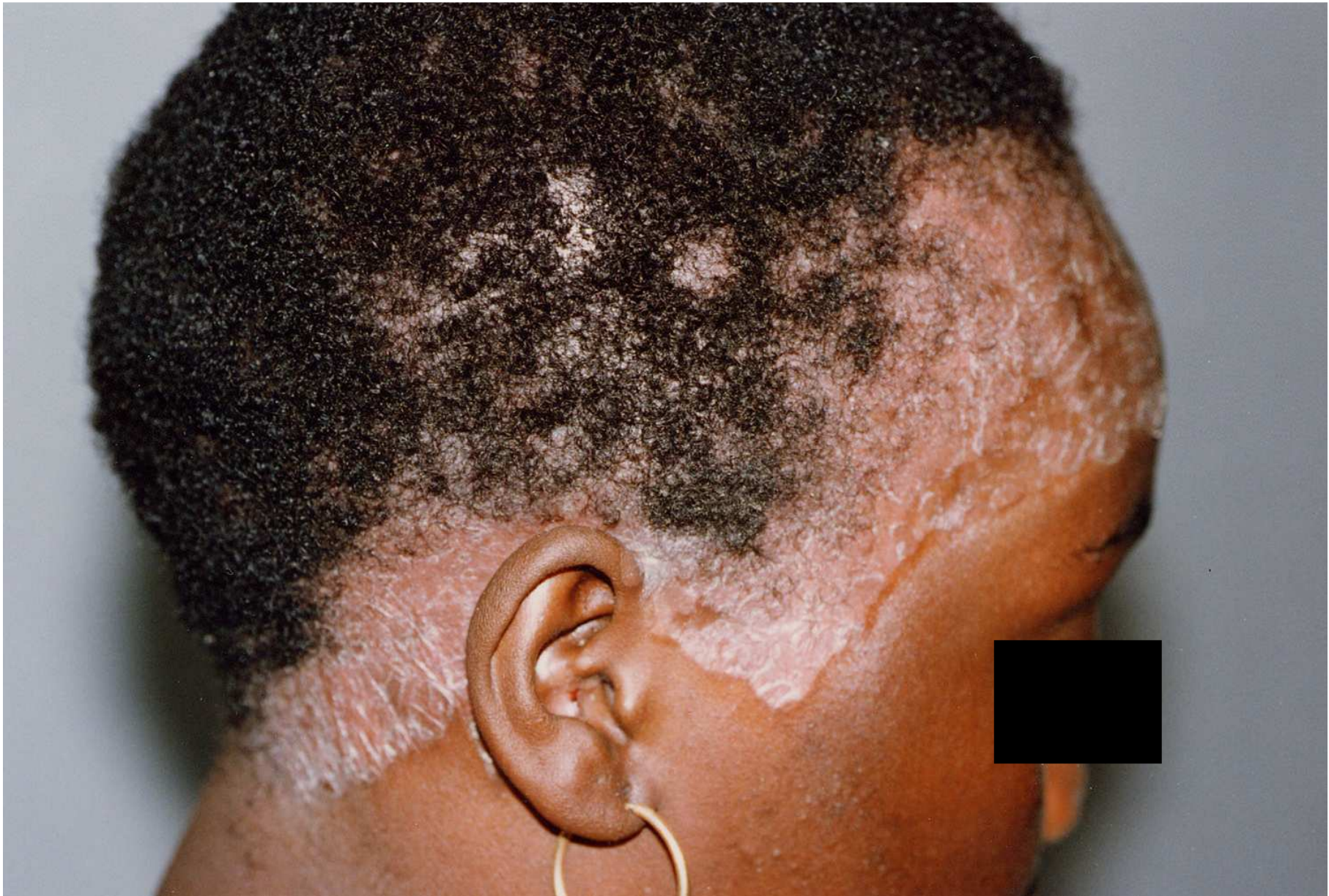

Psoriasis, scalp, detail of previous case

Credits for this slide: S. Noto, ILA Atlas of Leprosy (2009)