

Sequelae of bilateral ulnar and median nerves damage in leprosy



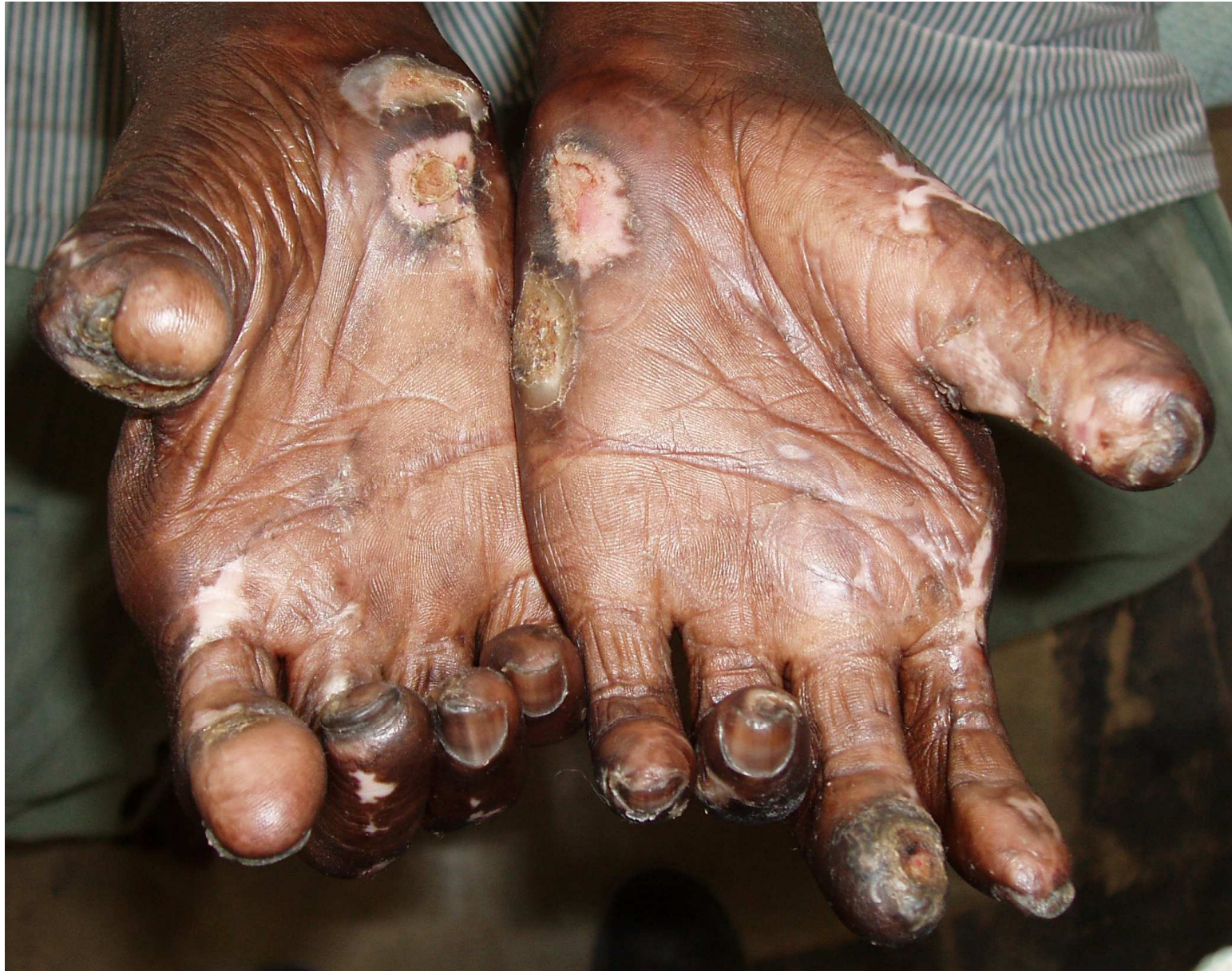

Credits for this slide: S. Noto, The ILA Atlas of Leprosy (2009)